Original paper

Combined intra-cavitary and interstitial image-guided adaptative brachytherapy for cervical stump carcinomas: technical and clinical results of six patients

Florent Guillemin, MD¹, Anne-Agathe Serre, MD¹, Frédéric Gassa, MD¹, Fabrice Lorchel, MD², Magali Sandt, MD¹, Frédéric Lafay, MD¹, Julien Charret, MD³, Corinne Rannou, MD⁴, Pascal Pommier, MD¹

¹Department of Radiotherapy, Centre Léon Bérard, Lyon, France, ²Department of Radiotherapy, University Hospital, Pierre Bénite, France, ³Department of Radiotherapy, Institut de Cancérologie de Bourgogne, Chalon-sur-Saône, France, ⁴Department of Radiology, Centre Léon Bérard, Lyon, France

Abstract

Purpose: According to European guidelines for cervix cancers, the management of cervical stump cancers should follow recommendations for patients without previous sub-total hysterectomy, but may require adaptation of radio-therapy modalities, especially brachytherapy (BT). However, data with modern BT technics are very scarce.

Material and methods: From May 2013 to March 2020, 6 patients (age range, 71-88 years) with cervical stump squamous cell carcinoma (previously treated by sub-total hysterectomy) have been treated with external beam radio-therapy (intensity-modulated radiation therapy – IMRT, 45 Gy in 25 fractions, 5 patients, or 50.4 Gy in 28 fractions, 1 patient), with concomitant chemotherapy in 2 patients, followed by image-guided adaptive brachytherapy with pulsed-dose-rate in 5 patients or high-dose-rate in 1 patient. We used Utrecht BT applicator (Elekta[®]), with the implant of interstitial needles within the parametrium (unilaterally in 3 and bilaterally in 3 patients), and/or within the residual cervix (3 patients). Dosimetry was based on GEC-ESTRO recommendations.

Results: The median high-risk (HR) and intermediate-risk (IR) clinical target volumes (CTV) were 14.5 cc (range, 12-35 cc) and 40 cc (range, 31-62 cc), respectively. The median dose (D_{90}) delivered to HR and IR CTVs were 81.2 (range, 78.2-89.8) and 68.95 (range, 64.3-72.3) Gy EQD₂, respectively. With a 26.5 months median follow-up (range, 10-92 months), we did not observe any local or distant recurrence. No grade 2 or more acute or late toxicities were reported.

Conclusions: Cervix brachytherapy with Utrecht applicator using interstitial needle is safe and effective in cervical stump cancer patients.

J Contemp Brachytherapy 2022; 14, 3: 248–252 DOI: https://doi.org/10.5114/jcb.2022.116434

Key words: brachytherapy, MRI, image-guided adaptive brachytherapy, cervical stump cancer.

Introduction

Cervical cancer is the fourth most common cancer among women worldwide, with an annual incidence of 570,000 cases and 311,000 deaths. In early stage, cervical cancer can be treated by surgery [1]. Treatment of locally advanced cervical cancer relies on a combination of external beam radiotherapy (EBRT) with concomitant chemotherapy, followed by cervix brachytherapy (BT) [2].

Major improvement has been achieved within the previous years, and image-guided adaptive brachytherapy (IGABT) has become the standard of care to improve tumor control and reduce acute and late toxicities [3]. For patients with a history of non-cancer-related partial hysterectomy, the management of cervical stump cancer should follow recommendations for patients without previous sub-total hysterectomy [2]. However, brachytherapy technique must be adapted to patient's anatomy, especially due to proximity of organs at risk.

Previous studies have reported the efficacy and feasibility of brachytherapy with cesium or radium sources, but to the best of our knowledge, there are very scarce data with modern image-guided brachytherapy [4].

The aim of this study was to report our experience in terms of technique and dosimetric and clinical outcomes of iridium-192 (¹⁹²Ir) IGABT in cervical stump carcinoma patients.

Address for correspondence: Pascal Pommier, Department of Radiotherapy, Centre Léon Bérard, 69373 Lyon Cedex 08, France, ∞ e-mail: pascal.pommier@lyon.unicancer.fr

Received: 18.02.2022 Accepted: 28.04.2022 Published: 26.05.2022

Material and methods

The study consisted of patients treated with IGABT for pathologically confirmed squamous cell carcinoma (SCC) or adenocarcinoma of the cervical stump at the Centre Léon Bérard between May 2013 and March 2020. All patients were treated using sub-total hysterectomy for non-carcinologic reasons at least 5 years before the diagnosis. All patients had received pelvic EBRT (with or without concomitant chemotherapy) before BT.

Pre-treatment workup encompassed a clinical gynecologic examination performed by a brachytherapist, and an MRI was performed to assess local extension, especially to the vagina and parametrium. Tumor response assessment before BT was based on MRI performed at the completion of EBRT, and a new clinical examination performed by a brachytherapist under anesthesia (general or epidural anesthesia) was carried out in the operating room at the time of BT.

BT procedure

Tandem-ovoid Utrecht applicator (Elekta[®], Veenendaal, the Netherlands) was used for all patients (Figure 1). The intra-uterine tube was placed in the residual cervical cavity, with a length adapted to the hysterometry, and two ovoids were inserted as close as possible to the cervix. Additional interstitial needles were systematically inserted within the cervix (using internal holes of the ovoids) and/or within the parametrium (external holes of the ovoids). Whole procedure was guided using pre-operative transrectal echography.

At the end of the procedure, fluoroscopy was performed to verify the position of the applicator and needles. The position of the applicator was secured with a Vaseline gauze placed in the vagina to prevent accidental removing of the applicators. Target volumes (HR-CTV and IR-CTV) and organs at risk (OARs) delineation were performed on a 3D post-operative CT scan and, when available, a post-operative MRI fused with CT [5], following GEC-ESTRO recommendations [6] (Figure 2). Dosimetry was performed on Oncentra® Brachy v.4.5 software (Elekta). Dose prescription for CTVs and dose constraints for OARs followed GEC-ES-TRO recommendations [6]. Low-dose-rate (PDR) or highdose-rate (HDR) BT techniques with ¹⁹²Ir source projectors (MicroSelectron® Digital v.2) were available. PDR-BT was delivered with one pulse per hour, 24 hours a day, while HDR-BT was delivered in 5 sessions, for 3 consecutive days, 2 sessions per day, at least 6 hours apart.

Data collection

Patients' information, including survival, tolerance, and toxicity were obtained from medical charts. Adverse events were graded using CTCAE v.4 criteria. This study was carried out in accordance with institutional guidelines and regulations.

Results

Patients, tumor characteristics, EBRT, and CT modalities are summarized in Table 1. From May 2013 to March 2020, 6 patients were treated at the Centre Léon Bérard for cervical cancer stump carcinoma (previously treated using sub-total hysterectomy) with brachytherapy using tandem-ovoid Utrecht applicator (Elekta®, Veenendaal, the Netherlands), in addition to pelvic EBRT. The median age was 82.5 years (range, 71-88 years). All tumors were squamous cell carcinoma, p16 positive. Four patients had a parametrial extension associated with a vaginal upper third extension in three cases. One patient was classified as T4 because of a bladder extension (muscle invasion with healthy mucosa on cystoscopy). Two patients were treated by EBRT and concomitant CT, and four patients with EBRT alone because of an advanced age and associated co-morbidities. The median time from the end of EBRT and BT was 22.5 days (range, 10-32 days). A complete or partial clinical response was achieved in 2 and 4 patients, respectively, at the time of BT. External parametrial interstitial needles were used in all patients, associated with internal cervical needles in three cases. Dosimetry was based on CT scan and MRI in four cases, and on CT-scan only in two patients. A pulsed-dose-rate technique was applied in all but one patient.

Dosimetric results

Brachytherapy modalities and dosimetric data are demonstrated in Table 2. Brachytherapy target volumes included residual gross tumor volume (GTV), high-risk clinical target volume (HR-CTV, with GTV and the residual cervix), and intermediate-risk clinical target volume (IR-CTV), including HR-CTV, plus a 5-10 mm margin and the initial tumor extension). The HR-CTV was small, less than 17 cc, except for one patient (35 cc). The mean HR-CTV D₉₀ was 81.2 Gy (> 80 Gy in all but one), with a minimal dose of 64 Gy to IR-CTV D₉₀. The dose constraints to OARs were respected; however, with a high D_{2cc} dose to the bladder (89 Gy EQD₂) for the patient with the highest HR-CTV volume.

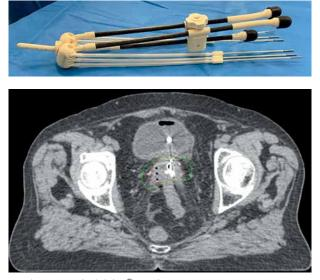

Fig. 1. Utrecht (Elekta®) applicator

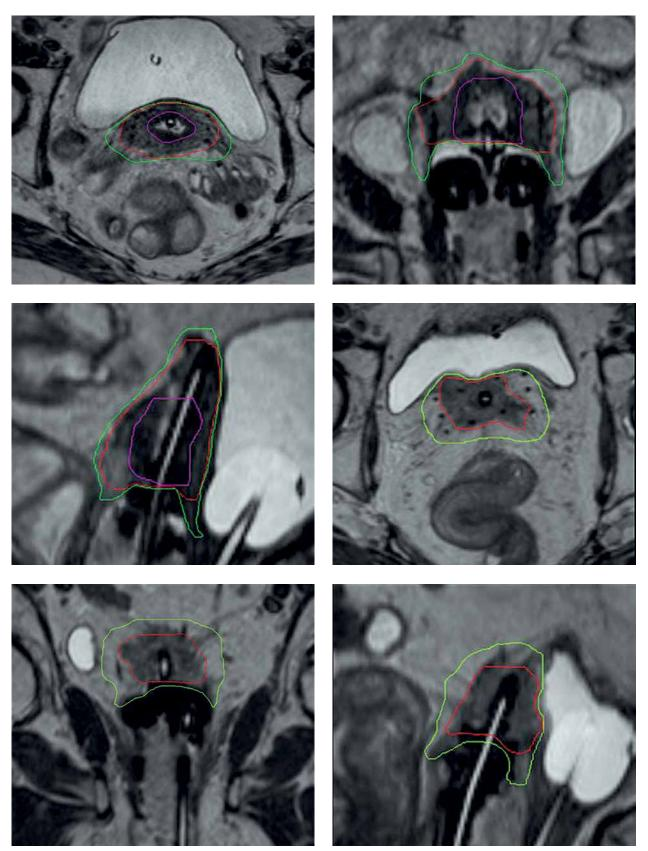

Fig. 2. Clinical target volume (2 examples). Pink - residual GTV, red - HR-CTV, green - IR-CTV

Table 1. Patients' characteristics

Patient	1	2	3	4	5	6
Age at diagnosis	88	84	88	81	71	79
TNM	T2bN0	T1bN0	T2bN0	T4N0	T2bN1	T2aN0
FIGO stage	IIB	IB1	IIB	IVA	IIIC1	IIA
Parametrial extension	Yes	No	Yes	Yes	Yes	No
Vaginal extension (upper 1/3)	Yes	No	Yes	No	Yes	No
TEP	Yes	Yes	No	Yes	Yes	Yes
TEP nodal extension	No	No	-	No	Yes	No
Lymph node dissection	No	No	No	No	Yes	No
Concomitant chemotherapy	No	No	No	No	Yes	Yes
EBRT (Gy)	45	45	45	45	45	50.4
Delay between EBRT and BT (days)	28	18	10	18	32	27

Table 2. Brachytherapy modalities and dosimetric data. All doses are expressed in Gy EQD2 using and α/β ratio of 10 for CTVs and 3 for OARs, with a summation of EBRT and BT doses

Patient	1	2	3	4	5	6
PDR or HDR	PDR	HDR	PDR	PDR	PDR	PDR
MRI	Yes	Yes	Yes	Yes	No	No
External needles	Yes	Yes	Yes	Yes	Yes	Yes
Internal needles	Yes	No	Yes	Yes	No	No
HR-CTV (cc)	15.8	35.0	12.0	14.5	13.5	16.3
IR-CTV (cc)	35.0	62.0	39.6	45.2	31.0	39.8
D ₉₀ HR (Gy EQD ₂)	84.0	80.1	81.5	89.8	78.2	80.9
D ₉₈ HR (Gy EQD ₂)	70.5	73.0	71.1	83.2	72.3	74.0
D ₉₀ IR (Gy EQD ₂)	64.3	72.3	68.9	70.9	69.0	65.3
D ₉₈ IR (Gy EQD ₂)	58.5	64.0	61.2	65.9	64.5	62.1
D _{2cc} bladder (Gy EQD ₂)	74.8	89.0	64.4	76.5	76.8	71.3
D _{2cc} rectum (Gy EQD ₂)	51.5	65.0	60.3	60.9	65.8	56.4
D _{2cc} bowel (Gy EQD ₂)	54.7	64.0	73.8	54.1	59.3	72.4
D _{2cc} sigmoid (Gy EQD ₂)	65.2	53.2	47.3	54.1	52.9	72.4

Clinical outcomes

Brachytherapy implantation was performed with no immediate toxicity (no perforation, no bleeding, and no infection). With a median follow-up of 26.5 months (range, 10-92 months), all patients achieved a complete response at the last follow-up. No acute or late grade 2 or more urinary or digestive toxicity were reported.

Discussion

To the best of our knowledge, only one case report of IGABT has been published to date. The technique used and the results are comparable to ours [4]. Six retrospective studies have evaluated brachytherapy in cervical stump cancer [7-12]. These studies were published between 1982 and 1997, and considered patients treated between 1953 and 1990, historically with radium in 4 papers (including one study with additional gold seed implanted in the parametrium), and cesium or iridium wires in 2 studies. In the radium series, oncologic results were similar with carcinomas developed on an intact uterus, but associated with frequent and severe toxicities.

Barillot *et al.* reported a large multicentric series of 213 patients with a cervical stump cancer treated either with radiotherapy alone (163 patients): EBRT + BT (86 patients), EBRT alone (75 cases), BT alone (2 patients), or radiotherapy associated with surgery (33 cases), most of all with BT first, followed by surgery (29 patients) with additional EBRT in 16 patients [9]. In that large series, brachytherapy combined with EBRT was associated with a higher loco-regional control compared to EBRT alone (81.5% vs. 38.5%). Loco-regional control was similar on equal stages between radiotherapy alone and treatment schemes including surgery, but the combined approach was associated with much more severe toxicity, including lethal complications.

Hannoun-Levi *et al.* reported a retrospective monocentric series of 77 patients with cervical stump cancer treated by EBRT + BT (45 patients), EBRT alone (27 patients), BT + surgery (3 patients), BT alone (1 patient) or BT + surgery + EBRT (1 patient) [11]. In this series, exclusive radiation therapy appeared to be as efficient as radio-surgery combination. In Barillot *et al.* multi-centric series and in Hannoun-Levi *et al.* mono-centric series, loco-regional control and toxicity rate were similar for cervical stump cancers when compared to data obtained by the authors in carcinomas developed in intact uterus, treated during the same periods in their respective institutions.

Our study presents detailed data to assess the dosimetric and clinical outcomes of modern brachytherapy technics, including 3D-optimized dosimetry, and Utrecht applicator for cervical stump carcinoma in 6 consecutive patients treated homogeneously with EBRT and BT. Because of the advanced age and associated comorbidity, only 2 patients of less than 80 years old received concomitant chemotherapy.

The placement of device is quite easy for a brachytherapist trained in modern cervix brachytherapy technic with interstitial implant. However, there is a need aware of the risk of uterine perforation with the uterine probe, and the need to use interstitial needle to allow an adequate dosimetry. Transrectal ultrasound may be very useful in that situation to adapt the uterine catheter and the length of parametrial needles.

Despite the vicinity of organs at risk (especially the intestine or sigmoid loops and bladder), the dosimetric results were satisfactory, both for target volume and organs at risk dose distribution, except for one patient with the bladder D_{2cc} exceeding 80 Gy. Most of all, these dosimetric results translate to date with the achievement of complete response in all patients, with no grade 2 or more reported toxicities. These results are in agreement with the literature, both in terms of tumor control [5] and toxicity [13-15]. This achievement has certainly been made possible by the insertion of interstitial needles within the residual cervix and the parametrium, considering tumor extension at the time of diagnosis and tumor shrinking after EBRT. Dosimetric and clinical positive impact of adding interstitial needles has been proven in modern series of cervix brachytherapy for intact uterine [16, 17], and this approach was already reported in cervical stump carcinoma series, including those using radium sources. The interest of parametric needles is crucial in the case of cervical stump: they make it possible to go beyond CTV, which is not possible with the uterine catheter.

Conclusions

To conclude, BT in addition to EBRT in cervical stump carcinoma is feasible and should be considered as a standard of care for cervix carcinoma developed after sub-total hysterectomy.

Acknowledgments

The authors acknowledge Ms. Sophie King for her review and correction of the manuscript.

Disclosure

The authors report no conflict of interest.

References

 Shen Z, Zhou Y, Cheng Y, Li M et al. Retrospective analysis of surgery for cervical stump carcinoma at early stage. *Mol Clin Oncol* 2018; 8: 352-355.

- Cibula D, Pötter R, Planchamp F et al. The European Society of Gynaecological Oncology/European Society for Radiotherapy and Oncology/European Society of Pathology guidelines for the management of patients with cervical cancer. *Radiother Oncol* 2018; 127: 404-416.
- 3. Pötter R, Tanderup K, Kirisits C et al. The EMBRACE II study: The outcome and prospect of two decades of evolution within the GEC-ESTRO GYN working group and the EMBRACE studies. *Clin Transl Radiat Oncol* 2018; 9: 48-60.
- Okada K, Oike T, Ando K et al. Cervical stump cancer treated with radiotherapy using computed tomography-guided brachytherapy. *Cureus* 2021; 13: e13789.
- Tanderup K, Fokdal LU, Sturdza A et al. Effect of tumor dose, volume and overall treatment time on local control after radiochemotherapy including MRI guided brachytherapy of locally advanced cervical cancer. *Radiother Oncol* 2016; 120: 441-446.
- Haie-Meder C, Pötter R, Van Limbergen E et al. Recommendations from Gynaecological (GYN) GEC-ESTRO Working Group (I): concepts and terms in 3D image based 3D treatment planning in cervix cancer brachytherapy with emphasis on MRI assessment of GTV and CTV. *Radiother Oncol* 2005; 74: 235-245.
- Miller BE, Copeland LJ, Hamberger AD et al. Carcinoma of the cervical stump. *Gynecol Oncol* 1984; 18: 100-108.
- Petersen LK, Mamsen A, Jakobsen A. Carcinoma of the cervical stump. *Gynecol Oncol* 1992; 46: 199-202.
- Barillot I, Horiot JC, Cuisenier J et al. Carcinoma of the cervical stump: a review of 213 cases. *Eur J Cancer* 1993; 29A: 1231-1236.
- Igboeli P, Kapp DS, Lawrence R, Schwartz PE. Carcinoma of the cervical stump: comparison of radiation therapy factors, survival and patterns of failure with carcinoma of the intact uterus. *Int J Radiat Oncol Biol Phys* 1983; 9: 153-159.
- Hannoun-Lévi JM, Peiffert D, Hoffstetter S et al. Carcinoma of the cervical stump: retrospective analysis of 77 cases. *Radiother Oncol* 1997; 43: 147-153.
- Kovalic JJ, Grigsby PW, Perez CA, Lockett MA. Cervical stump carcinoma. Int J Radiat Oncol Biol Phys 1991; 20: 933-938.
- Mazeron R, Fokdal LU, Kirchheiner K et al. Dose-volume effect relationships for late rectal morbidity in patients treated with chemoradiation and MRI-guided adaptive brachytherapy for locally advanced cervical cancer: Results from the prospective multicenter EMBRACE study. *Radiother Oncol* 2016; 120: 412-419.
- 14. Georg P, Pötter R, Georg D et al. Dose effect relationship for late side effects of the rectum and urinary bladder in magnetic resonance image-guided adaptive cervix cancer brachytherapy. Int J Radiat Oncol Biol Phys 2012; 82: 653-657.
- Mazeron R, Maroun P, Castelnau-Marchand P et al. Pulseddose rate image-guided adaptive brachytherapy in cervical cancer: Dose-volume effect relationships for the rectum and bladder. *Radiother Oncol* 2015; 116: 226-232.
- Mendez LC, Weiss Y, D'Souza D et al. Three-dimensional-guided perineal-based interstitial brachytherapy in cervical cancer: A systematic review of technique, local control and toxicities. *Radiother Oncol* 2017; 123: 312-318.
- Pötter R, Tanderup K, Schmid MP et al. MRI-guided adaptive brachytherapy in locally advanced cervical cancer (EM-BRACE-I): a multicentre prospective cohort study. *Lancet Oncol* 2021; 22: 538-547.